LES OS DU MEMBRE THORACIQUE

Dr Yebdri-Chabane
Nov 2016

CLAVICULE

VUE SUPÉRIEURE

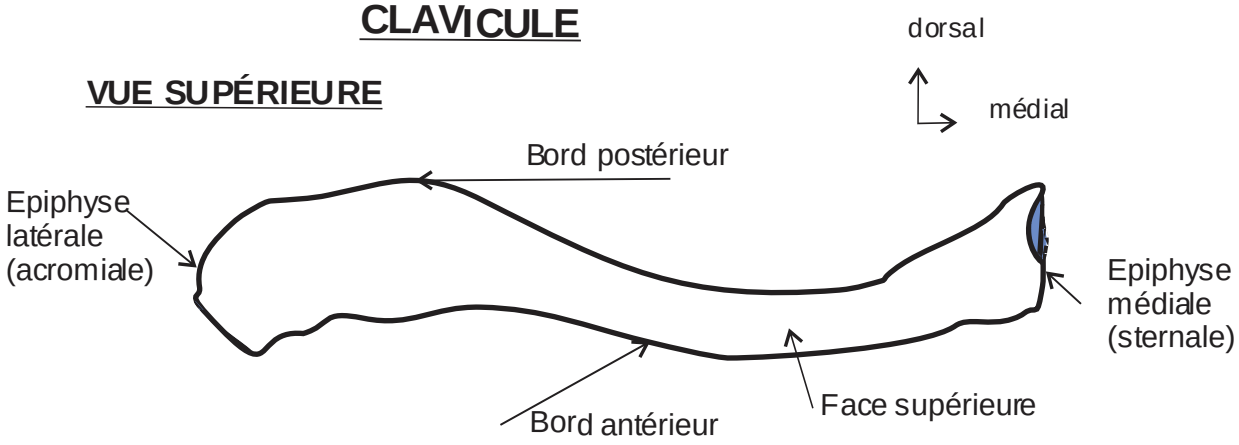

VUE INFÉRIEURE

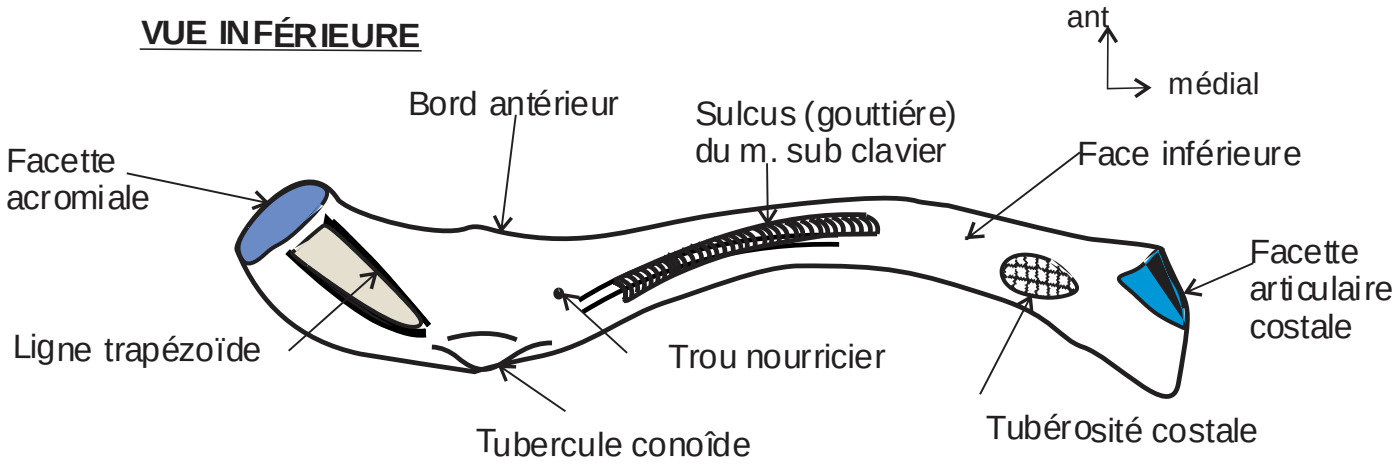

SCAPULA

VUE VENTRALE

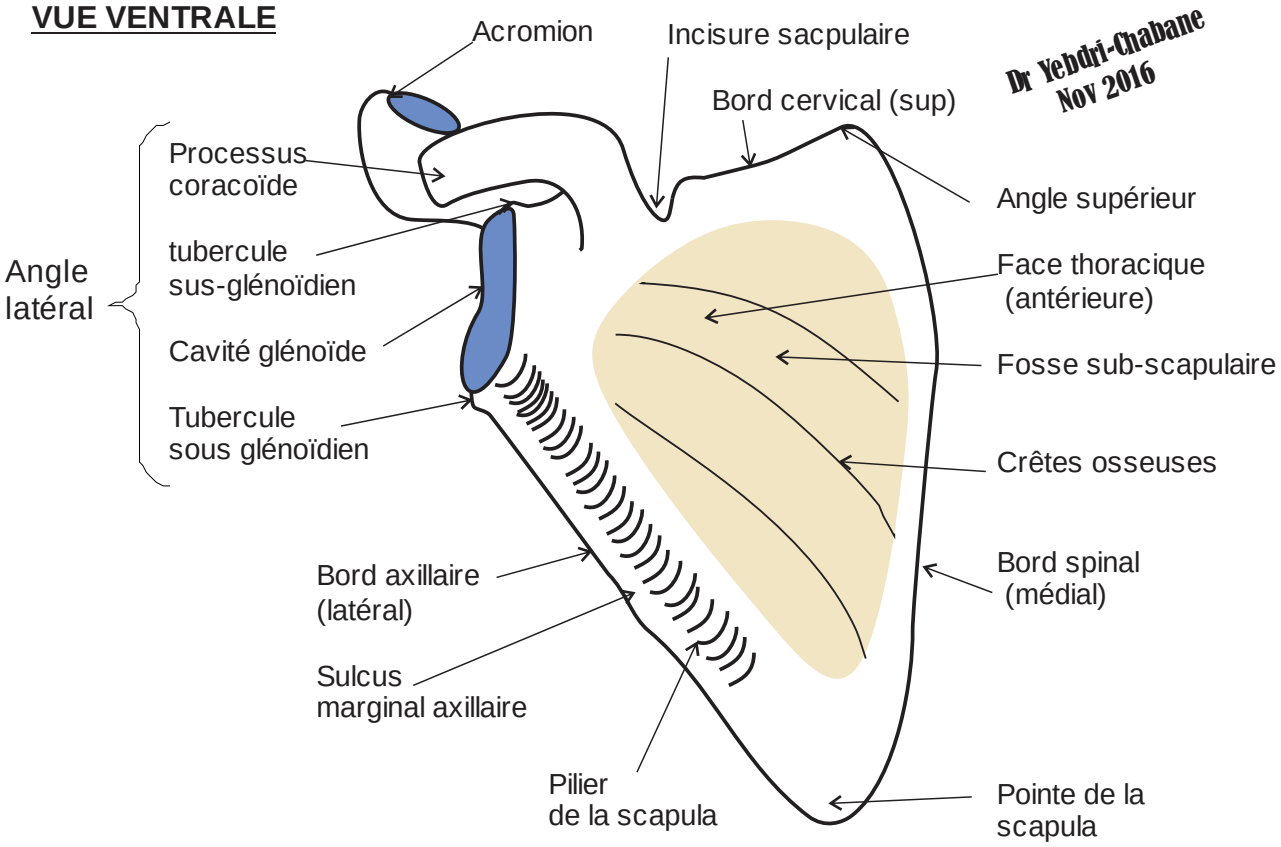

VUE DORSALE

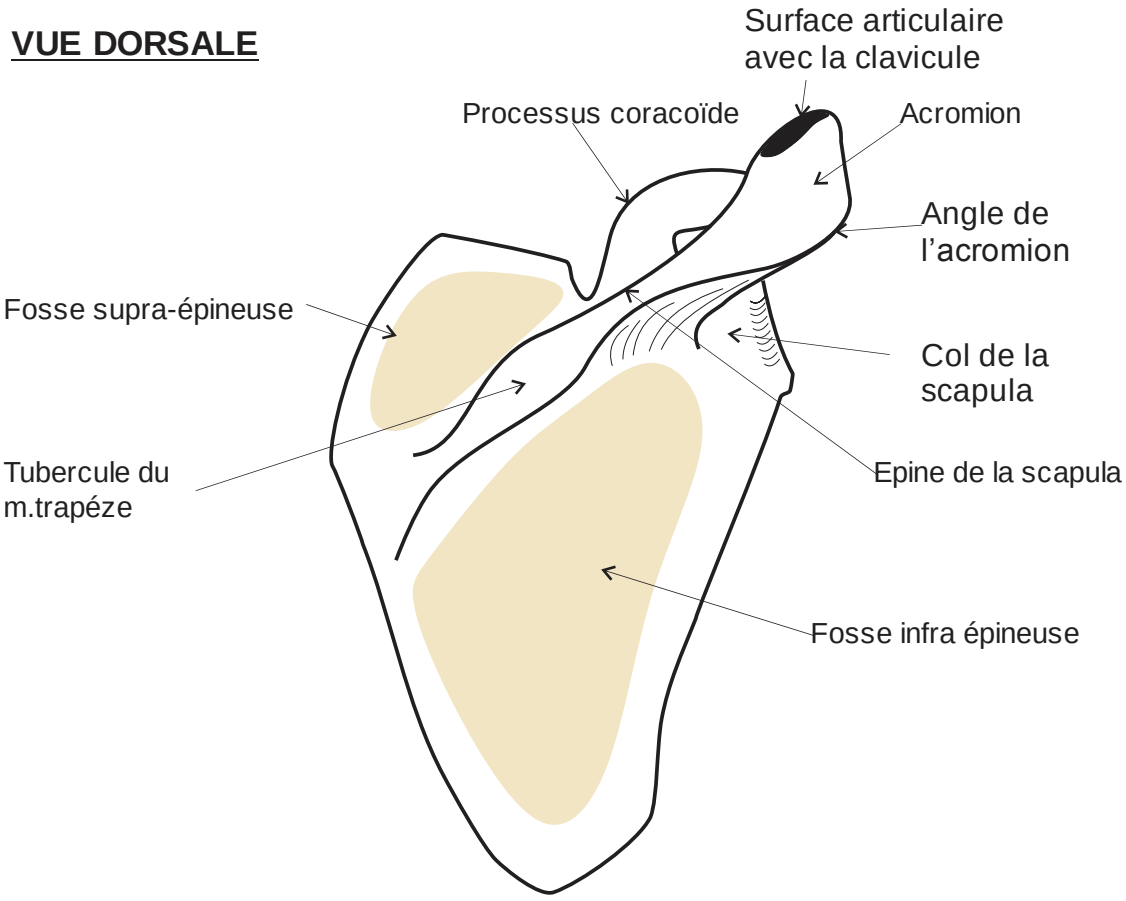

L'OS DU BRAS
HUMÉRUS

Dr Yebdri-Chabane
Nov 2016

Vue antérieure

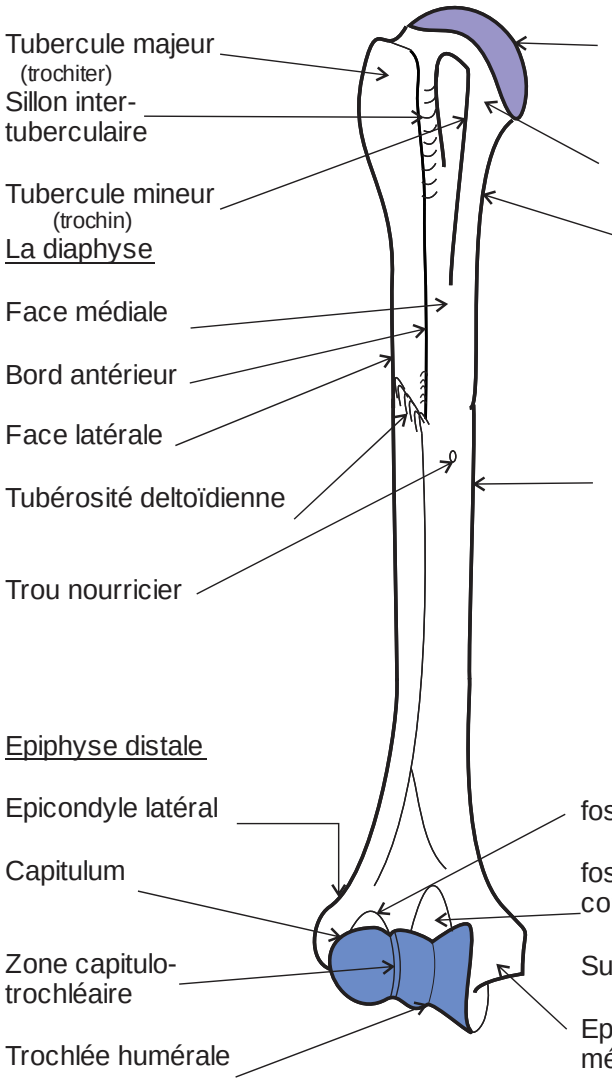

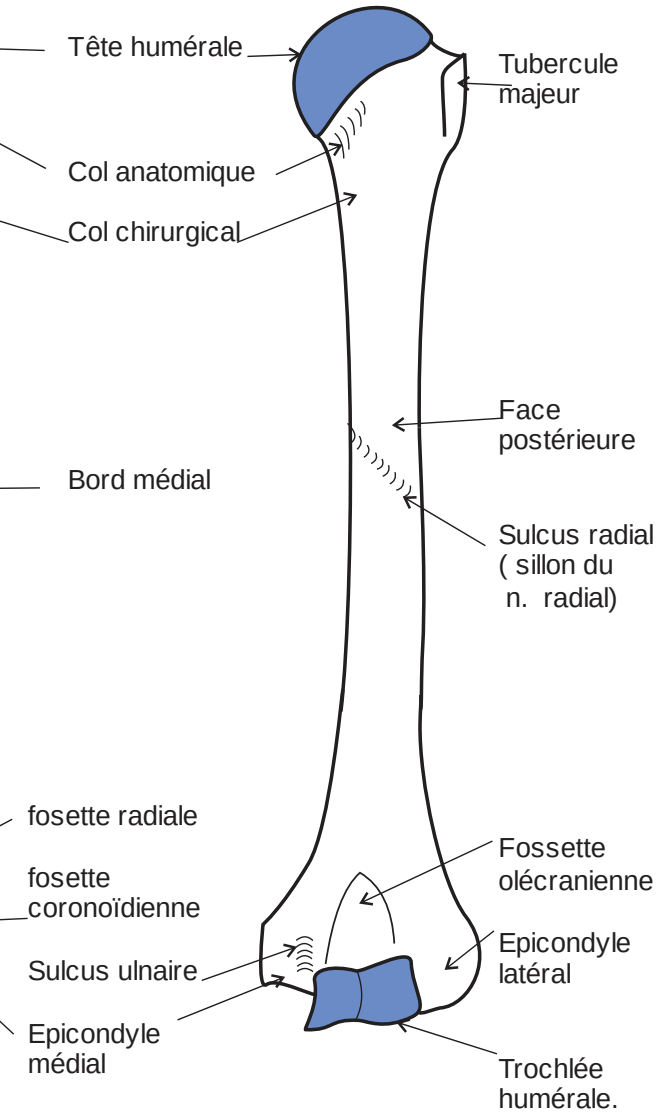

Vue postérieure

COUPE TRANSVERSALE DE L'HUMÉRUS

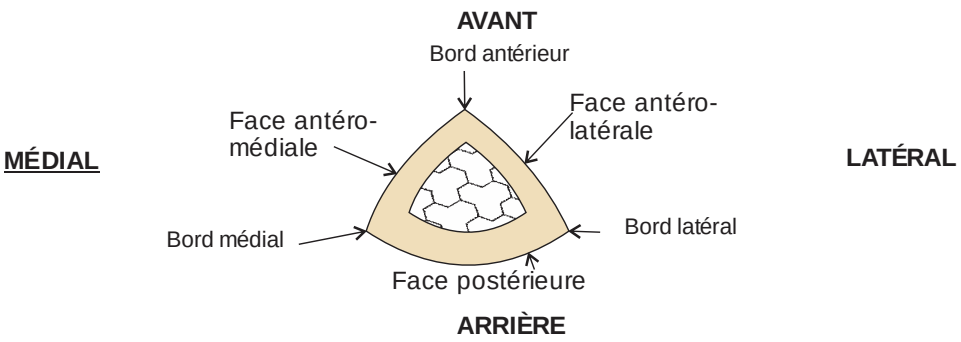

VUE ANTERIEURE DES OS DE L'AVANT BRAS

Dr Yebdri-Chabane
Nov 2016

Le Radius

Tête radiale

Col

Tubérosité radiale

Bord antérieur

Foramen nourricier

Face antérieure

Epiphyse distale

processus styloïde radial

L'Ulna

Olécrâne

Incisure trochléaire

Processus coronoïde

Tubérosité ulnaire

Incisure radiale

Crête supinatrice

Fosse supinatrice

Tête ulnaire

Circonference

Processus styloïde

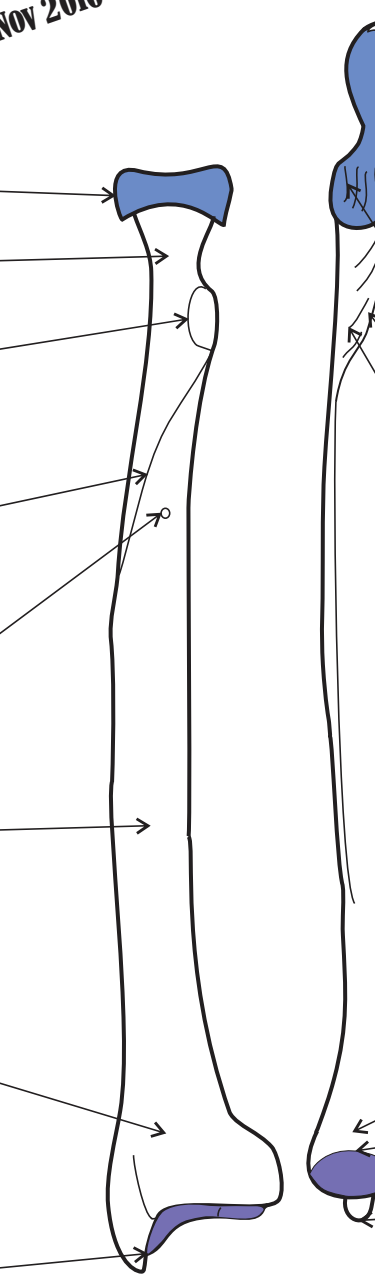

COUPE TRANSVERSALE DES OS DE L'AVANT BRAS

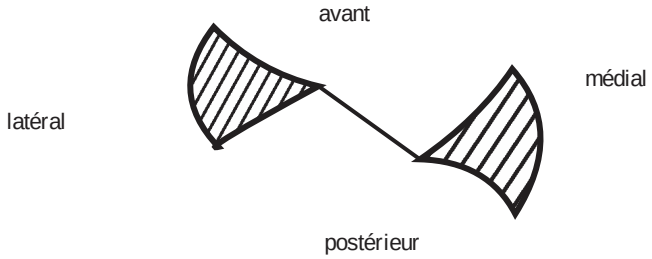

LES OS DE L'AVANT BRAS
VUE POSTÉRIEURE

Dr Yebdri-Chabane
Nov 2016

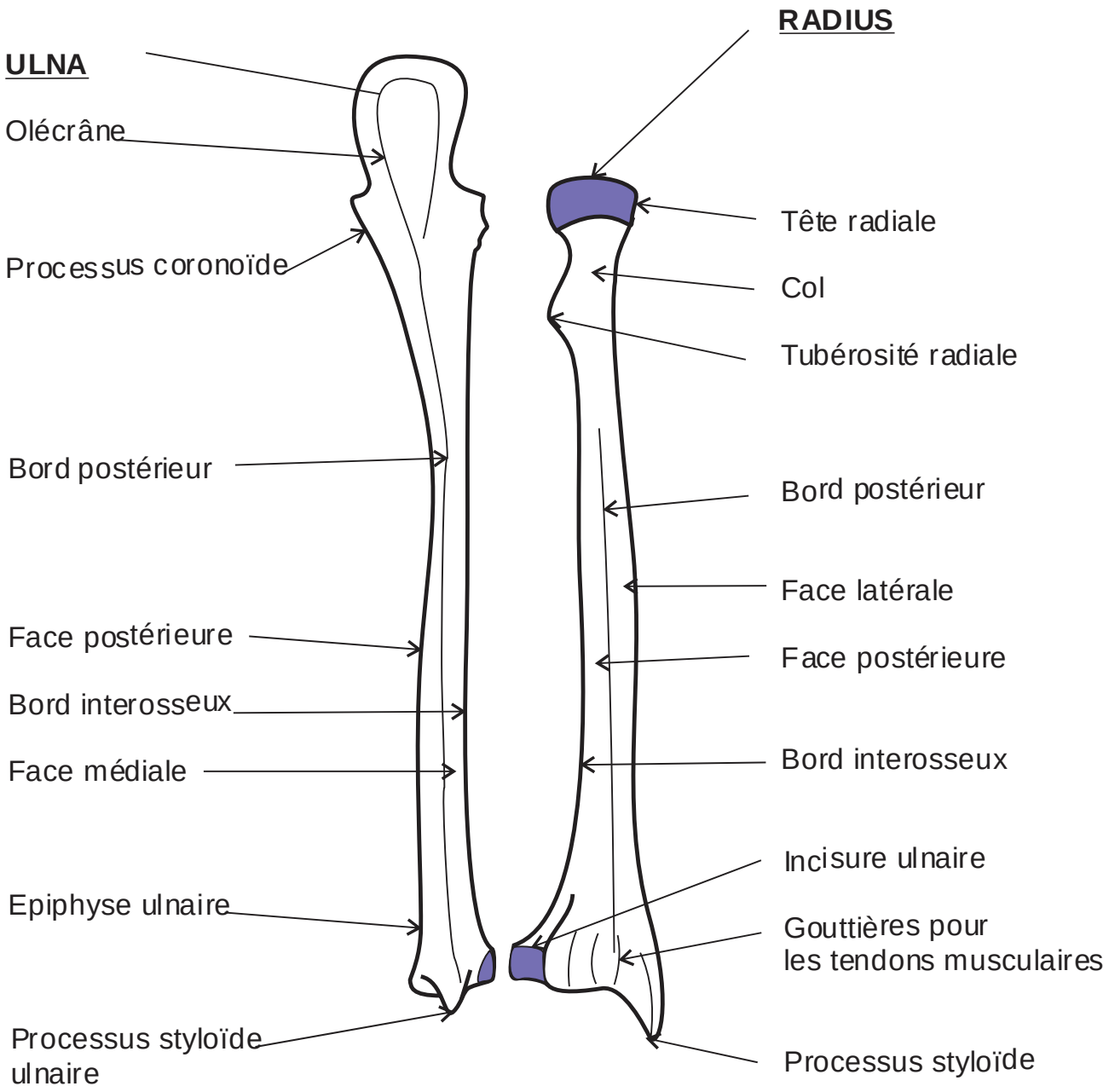

VUE ANTÉRIEURE DES 0S DE LA MAIN

Carpe

Métacarpes

Phalanges

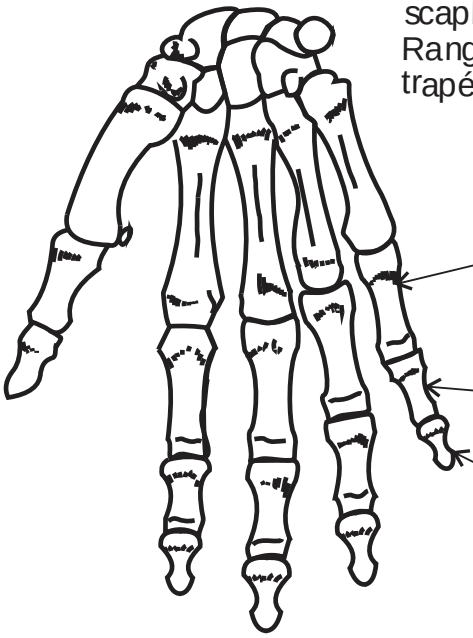

Rangée proximale, de dh en dd:
scaphoïde, lunatum, triquétrum, pisiforme
Rangée distale:
trapéze, trapézoïde, capitatum, hamatum

M1, M2, M3, M4, M5

phalanges proximales
base-corps-tête

Phalanges intermédiaires

Phalanges distales